

	IJ	рa	uh.	1	51	11	1D	ú		
-	Å	la:	lle	al	4	1	91	15	44	
			1	1	1					

Upsala Journal of Medical Sciences

ISSN: 0300-9734 (Print) 2000-1967 (Online) Journal homepage: https://www.tandfonline.com/loi/iups20

Osteosarcoma of the patella: A case report

Shuichi Chida, Hiroyuki Nagasawa, Kyoji Okada & Yoichi Shimada

To cite this article: Shuichi Chida, Hiroyuki Nagasawa, Kyoji Okada & Yoichi Shimada (2012) Osteosarcoma of the patella: A case report, Upsala Journal of Medical Sciences, 117:3, 342-346, DOI: 10.3109/03009734.2011.649865

To link to this article: https://doi.org/10.3109/03009734.2011.649865

$\mathbf{\Theta}$	

© Informa Healthcare



Published online: 27 Dec 2011.

(ß

Submit your article to this journal 🖸

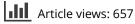



View related articles



Citing articles: 4 View citing articles 🗹

CASE REPORT

Osteosarcoma of the patella: A case report

SHUICHI CHIDA¹, HIROYUKI NAGASAWA¹, KYOJI OKADA² & YOICHI SHIMADA¹

¹Department of Orthopedic Surgery, Akita University Graduate School of Medicine, 1-1-1 Hondo, Akita, 010-8543, Japan, and ²Department of Physical Therapy, Akita University Graduate School of Medicine, 1-1-1 Hondo, Akita, 010-8543, Japan

Abstract

We present a rare case of osteosarcoma involving the patella. A 30-year-old Japanese woman first consulted our outpatient clinic with a 2-year history of knee pain. Radiographs showed an enlargement of the patella with irregular distribution of both osteolytic and sclerotic lesions. Computed tomography and magnetic resonance imaging demonstrated soft tissue extension at the anterior part of the patella. Incisional biopsy showed abundant osteoid formation by spindle-shaped malignant cells, and the histological diagnosis was conventional osteosarcoma. The patient underwent preoperative chemotherapy, but there was no response. Furthermore, she developed a pathological fracture during chemotherapy. She underwent above-theknee amputation with postoperative chemotherapy. She developed multiple metastases in the thoracic vertebrae 20 months after the surgery. At the most recent examination, she remains alive with multiple spinal metastases without paralysis 4 years after the surgery.

Key words: Osteosarcoma, patella, treatment

Introduction

The patella is an uncommon site for primary bone tumor, and benign tumors are more common than malignant tumors (1). Osteosarcoma of the patella is extremely rare, and six such cases have been reported. We report a case of osteosarcoma of the patella with a review of the literature.

Case report

In June 2004, a 30-year-old Japanese female initially consulted a local physician with a 6-month history of right knee pain and was treated with a non-steroidal anti-inflammatory drug. In December 2005, she consulted another local clinic since the knee pain had increased and was referred to our out-patient clinic.

On physical examinations, redness and swelling of the anterior aspect of the knee were noted, and

flexion of the knee joint was restricted to 120°. She could not raise her lower leg against gravity because of muscle atrophy around the right thigh. On radiographs, the right patella was enlarged, and the cortical shell was irregularly discontinuous. Osteolytic and osteoblastic lesions were irregularly distributed in the patella (Figure 1). Computed tomography showed an intraosseous osteolytic lesion and soft tissue extension at the anterior part to the patella (Figure 2). Magnetic resonance imagings also demonstrated an intraosseous lesion extending into the anterior subcutaneous tissue. The lesion showed low signal intensity on T1-weighted images. On T2-weighted images, the proximal part of the lesion showed low signal intensity with partial high-signal areas, and the distal part showed high signal intensity with focal low-signal areas (Figure 3). Incisional biopsy demonstrated a proliferation of spindle-shaped atypical cells with condensation of chromatin and abundant osteoid

(Received 10 November 2011; accepted 12 December 2011) ISSN 0300-9734 print/ISSN 2000-1967 online © 2012 Informa Healthcare DOI: 10.3109/03009734.2011.649865

Correspondence: Shuichi Chida, MD, Department of Orthopedic Surgery, Akita University Graduate School of Medicine, 1-1-1 Hondo, Akita, 010-8543, Japan. Fax: +81 18 836 2617. E-mail: cshuichi@doc.med.akita-u.ac.jp



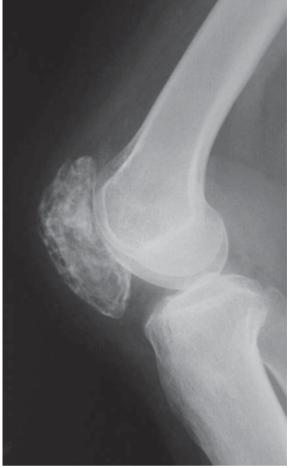

Figure 1. A lateral radiograph of the right knee. The right patella was enlarged, and its cortical shell was irregularly discontinued. Osteolytic and osteoblastic lesions were irregularly distributed in the patella.

formation (Figure 4). The histological diagnosis was fibroblastic osteosarcoma.

The patient underwent chemotherapy including high-dose ifosfamide, adriamycin, and cisplatin. However, these were not clinically effective, and the response was estimated as progressive disease. Furthermore, she developed a pathological fracture of the patella during chemotherapy. Therefore, we performed above-the-knee amputation in April 2006. The surgical specimen showed extensive remnant of tumor cells, and the effect of the chemotherapy was evaluated as 'poor'. High-dose methotrexate, adriamycin, and cisplatin were administrated postoperatively. In December 2007, she developed multiple metastases in the thoracic vertebrae. She again underwent chemotherapy including high-dose ifosfamide, adriamycin, and cisplatin. At the most recent examination in 2010, she remains alive with metastatic disease in the thoracic spine without paralysis.

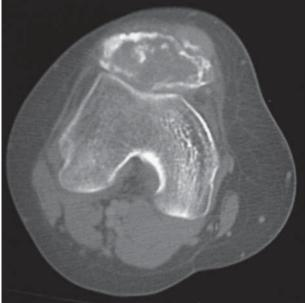

Figure 2. Computed tomography showing an intraosseous osteolytic lesion and soft tissue extension at the anterior part to the patella.

Discussion

Among primary malignant bone tumors, osteosarcoma is the most frequent. Osteoid and/or bone produced by malignant cells is fundamental to making a diagnosis of osteosarcoma. The metaphyseal parts of the long bone, especially the region of the knee, are common sites. Although osteosarcoma shows a predilection for both the distal femur and proximal tibia, the patella is not a common site. In the Mayo Clinic series, there was only one case showing an osteosarcoma of the patella among 1649 cases of osteosarcoma (2). Benign tumors are more frequent than malignant tumors in patella (73%) versus 27%) (1). The patella is considered to have similarity in ossification with the epiphysis of the long bone. It may be reasonable that giant cell tumors and chondroblastomas, which are regarded as epiphyseal tumors, are the most common in patella (1,3-5). Among malignant neoplasms of the patella, hemangioendothelioma, lymphoma, metastasis, and osteosarcoma were reported (2).

To our knowledge, eight cases of osteosarcoma in the patella, including the current case, have been reported in the English literature (Table I). Characteristically, three of the eight cases were associated with factors linked to the development of osteosarcoma, such as post-radiation status (case 3), Rothmund– Thomson syndrome (case 4), and Werner syndrome (case 5), respectively (6–8). Furthermore, in contrast to conventional osteosarcomas, the ages of the eight patients were relatively high. Patient ages at diagnosis

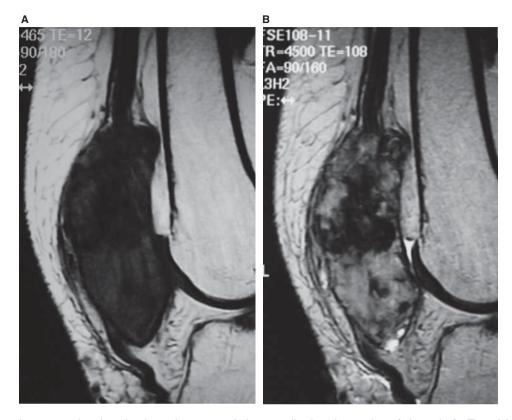

Figure 3. Magnetic resonance imagines showing an intraosseous lesion extending into the anterior soft tissue. A: On T1-weighted images, the lesion showed low signal intensity. B: On T2-weighted images, the proximal part of the lesion showed low signal intensity with partial high-signal areas, and the distal part showed high signal intensity with focal low-signal areas.

ranged from 18 years to 54 years (median, 38 years), and five of the eight patients (75%) were in the fourth (cases 2, 5, and 8) or sixth (cases 3, 6, and 7) decade of life. This age distribution may be caused by pre-existing conditions such as irradiation and genetic disorder.

Of the eight cases, clinical courses were available in seven. Six of the seven patients presented with pain and swelling of the patella, whereas the current case initially presented with anterior knee pain only. The interval from onset of symptoms to definitive diagnosis ranged from 3 months to 3 years (median 13 months) and tends to be prolonged due to misdiagnosis or failure to consider the potential for malignancy. In only one patient (case 3) was biopsy performed at the initial presentation. The patient subsequently underwent chemotherapy and surgery and has remained well for 120 months to date (Okada et al., with recent personal communication) (6). Two cases (cases 2 and 6) that had metastatic lesions at the initial presentation were managed in the same manner as case 3(9,10). However, both patients died of lung metastasis. In the remaining three cases, including the current case, a biopsy was not initially performed, and these patients initially underwent inadequate treatment such as patellectomy with inadequate surgical margin (cases 1 and 4) (7,11)

or conservative management (current case). Of these three cases, one (case 1) died of metastatic disease, one (current case) remains alive with metastatic disease, and one (case 4) has remained alive and well for 24 months to date. Delay in the diagnosis

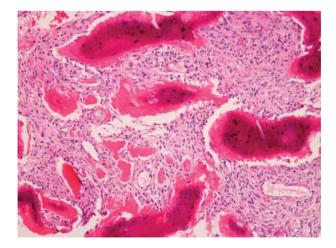

Figure 4. Middle-power view of the biopsied specimens of the patella showing a proliferation of spindle-shaped atypical cells with condensation of chromatin and abundant osteoid formation ($\times 100$, hematoxylin and eosin).

Author, year (ref) Age/Sex Interval ^a 1. Goodwin, 1961 (11) 24/M 6 months 2. Nagai, 1993 (9) 34/F 7 months 3. Okada, 1994 (6) 54/M 3 months 4. Ferguson, 1997 (7) 18/F NA 5. Ishikawa, 2000 (8) 35/F NA							
 (11) 24/ M 34/F 34/F 54/M 54/M 18/F 35/F 		M0/1	Initial Tx	Biopsy	Second Tx	Associated factors	Prognosis
34/F 54/M (7) 18/F 8) 35/F	onths	0	Patellectomy	I	AKA	None	DOD
54/M (7) 18/F 8) 35/F	onths	MI	Steroid injection	+	Chemo + AKA	None	1 month, DOD
18/F 35/F	onths	0	Chemo + patellectomy	+		Post-radiation	120 months, NED ^a
35/F		0	Patellectomy	I	Knee resection	Rothmund– Thomson syndrome	25 months, NED
		NA	NA	NA	NA	Werner syndrome	NA
6. McGrath, 2006 (10) 53/M 3 months	onths	IM	Steroid injection	+	Chemo + Knee resection	None	15 months, DOD
7. Cho, 2009 (12) 53/F 3 years	ears	0	NA	+	Reconstruction after patellectomy	None	26 months, NED
8. The current case 31/F 2 years	cars	0	NSAIDs	+	Chemo + AKA	None	48 months, AWD
^a Interval from the onset of symptoms to definitive diagnosis. ^b Personal communication from the authors. AKA = above-the-knee amputation; AWD = alive with disease; steroidal anti-inflammatory drugs; $Tx =$ treatment.	5	emo = system	ic chemotherapy; DO)D = died of di	isease; NA = not available	Chemo = systemic chemotherapy; DOD = died of disease; NA = not available; NED = no evidence of disease; NSAIDs = non-	:ase; NSAIDs = non-

Osteosarcoma of the patella: A case report

345

and inadequate management at the initial presentation might be related to the poor prognosis.

Ferguson et al. recommended that a definitive diagnosis should always be obtained before any treatment of the bone lesion is initiated (7). Case 3, who was diagnosed by biopsy prior to the start of any treatment and was treated with both preoperative and postoperative chemotherapy, has shown a good clinical result. The importance of a definitive diagnosis by a biopsy should be stressed when encountering patella tumors in clinical practice.

Declaration of interest: The authors report no conflicts of interest. The authors alone are responsible for the content and writing of the paper.

References

- Mercuri M, Casadei R. Patellar tumors. Clin Orthop Relat Res. 2001;38:35–46.
- Unni KK. Dahlin's bone tumors: General aspects and data on 11,087 cases. Fifth ed. Philadelphia: Lippincott-Raven; 1996. p 1–9.

- Kransdorf MJ, Moser RP Jr, Vinh TN, Aoki J, Callaghan JJ. Primary tumors of the patella. A review of 42 cases. Skeletal Radiol. 1989;18:365–71.
- O'Mara JW, Keeling J, Montgomery EA, Aaron AD. Primary lesions of the patella. Orthopedics. 2000;23:328–348, 370, 376–7.
- Bhagat S, Sharma H, Bansal M, Reid R. Presentation and outcome of primary tumors of the patella. J Knee Surg. 2008; 21:212–16.
- Okada K, Sato K, Abe E, Kataoka Y, Miyakoshi N, Ishikawa N, et al. Case report 858: postradiation osteosarcoma of the patella. Skeletal Radiol. 1994;23:471–4.
- Ferguson PC, Griffin AM, Bell RS. Primary patellar tumors. Clin Orthop Relat Res. 1997;336:199–204.
- Ishikawa Y, Miller RW, Machinami R, Sugano H, Goto M. Atypical osteosarcomas in Werner syndrome (adult progeria). Jpn J Cancer Res. 2000;91:1345–9.
- Nagai S, Okuda N, Azuma H, Suzuki M, Takahama M. Osteosarcoma of the patella. A case report. Clin Orthop Relat Res. 1993;289:243–6.
- McGrath BE, Schlatterer D, Mindell ER. Case reports: osteogenic sarcoma of the patella spread to lateral meniscus after arthroscopy. Clin Orthop Relat Res. 2006;444:250–5.
- Goodwin MA. Primary osteosarcoma of the patella. J Bone Joint Surg Br. 1961;43:338–41.
- Cho Y, Kim JD, Chung SH. Osteosarcoma of the patella: biologic reconstruction with allograft. Orthopedics. 2009; 32:pii: orthosupersite.com/view.asp?rID = 43783; doi:10. 3928/01477447-20090818-27.